



2025

KARNATAKA RADIOLOGY EDUCATION PROGRAM

SPOTTERS



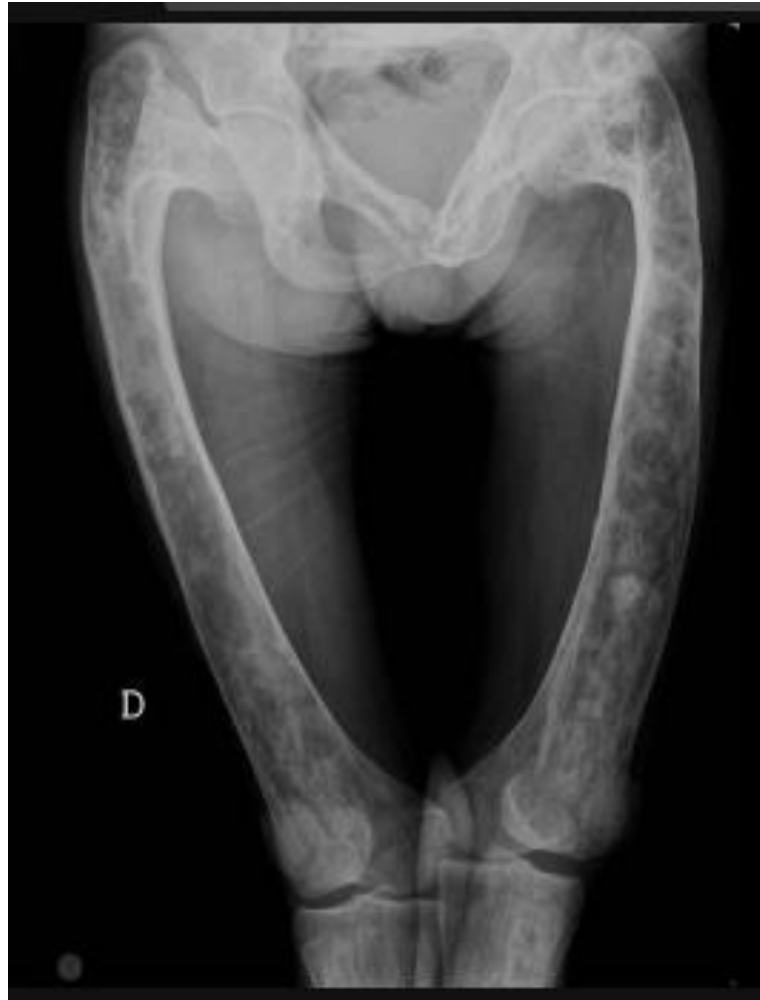

Shepherd crook deformity in Fibrous dysplasia

- coxa varus angulation of the proximal femur

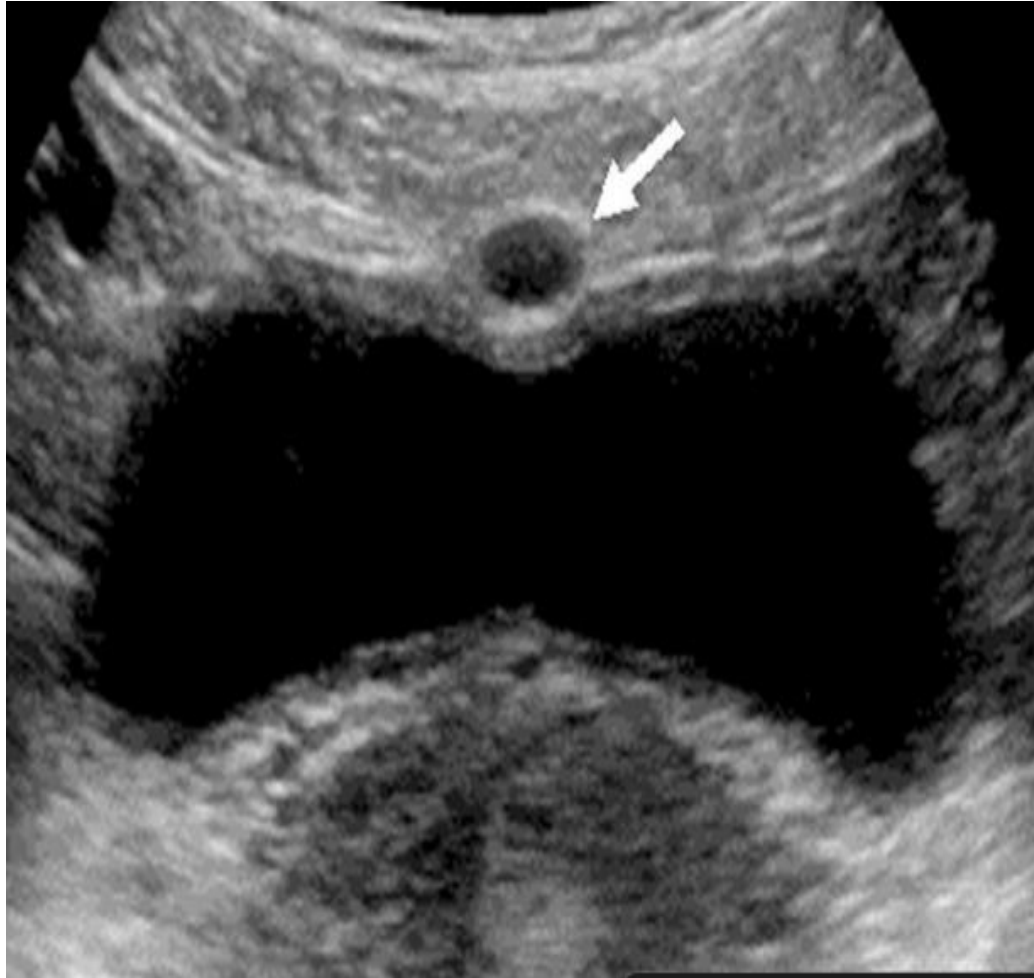

Urachal cyst



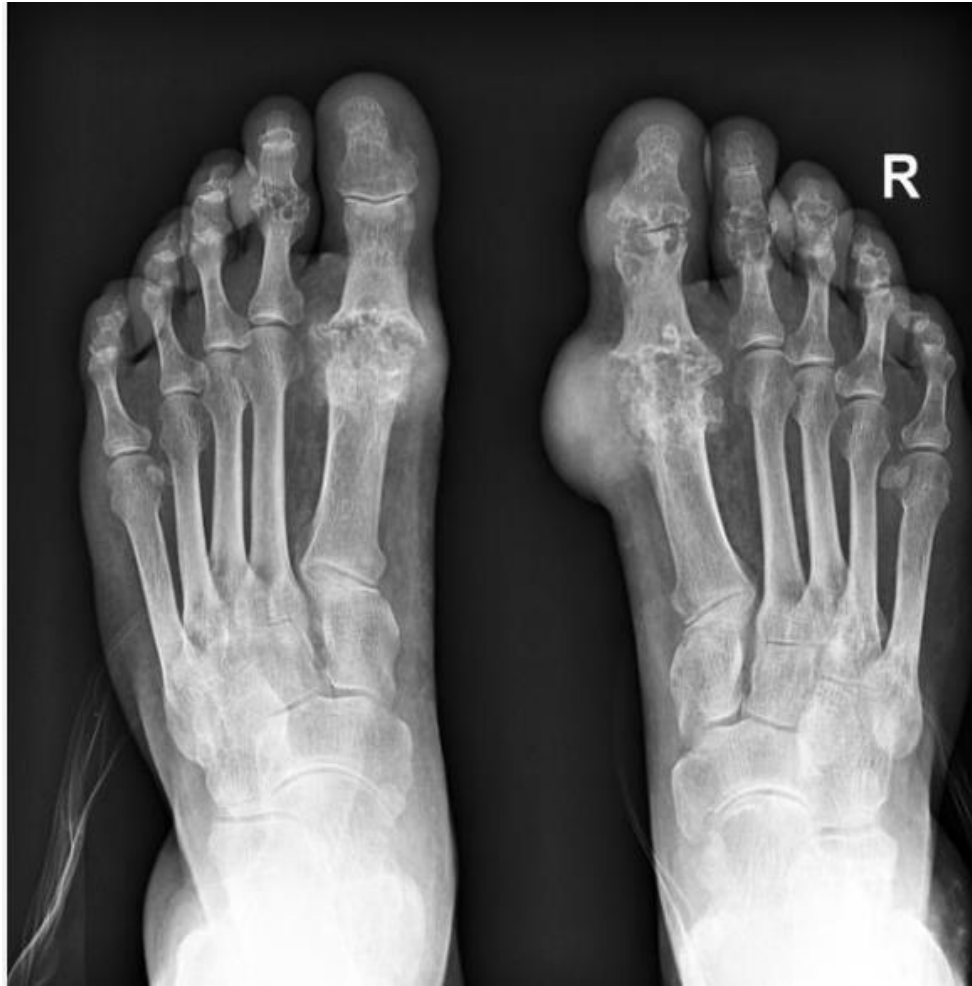

Gouty arthritis



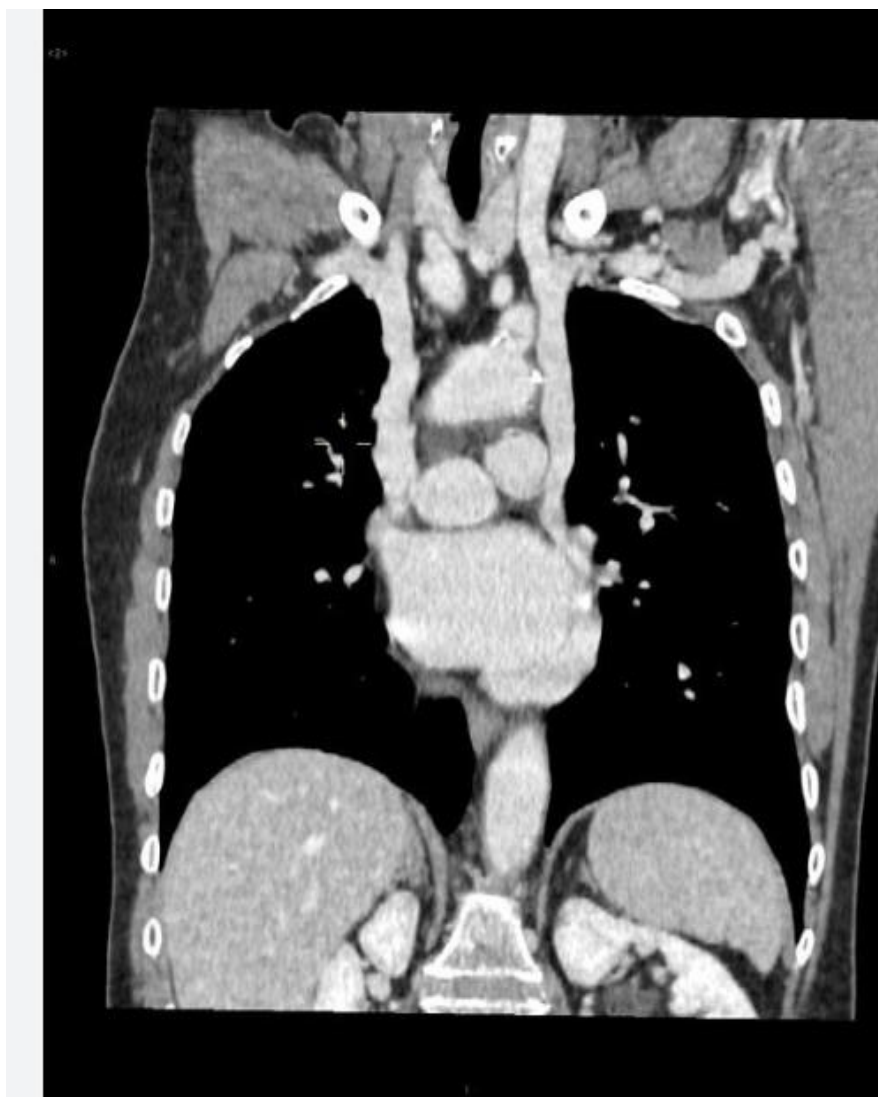

Persistent left SVC



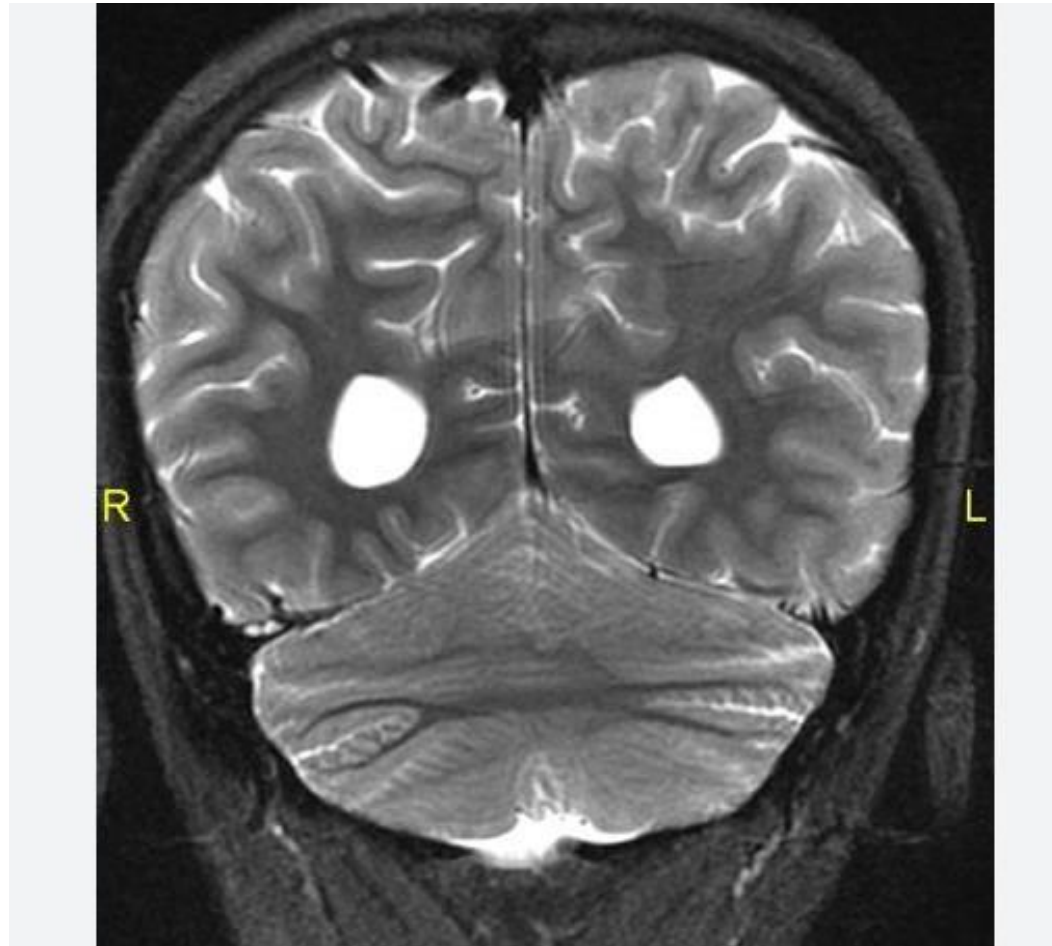

Rhombencephalosynapsis

- absence of the vermis and continuity of the cerebellar hemispheres, dentate nuclei, and superior cerebellar peduncles